

# Collagene Colitis

typische Befundkonstellation der

- klinischen
- endoskopischen
- histologischen

Befunde

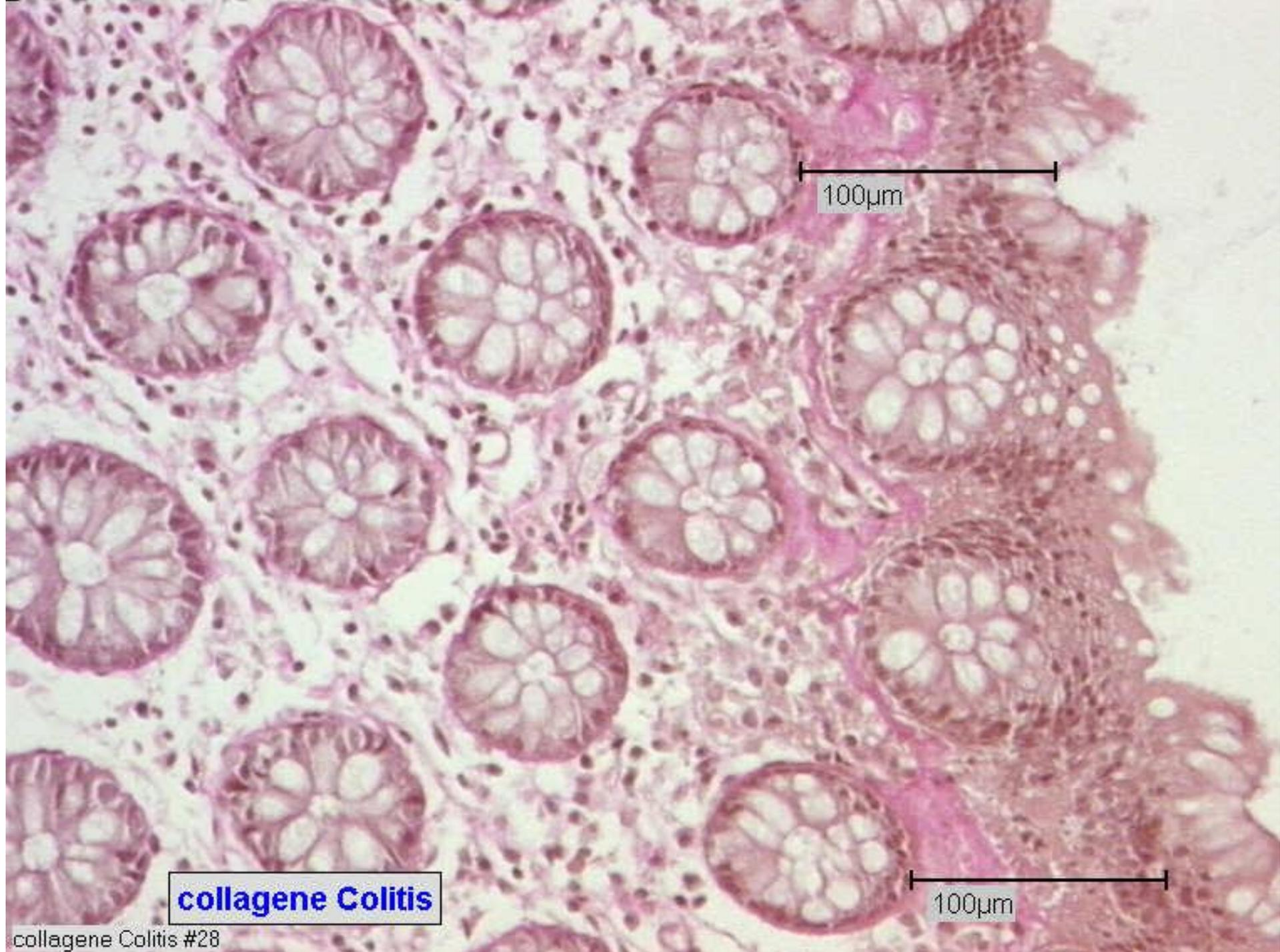

**collagene Colitis**

collagene Colitis #28



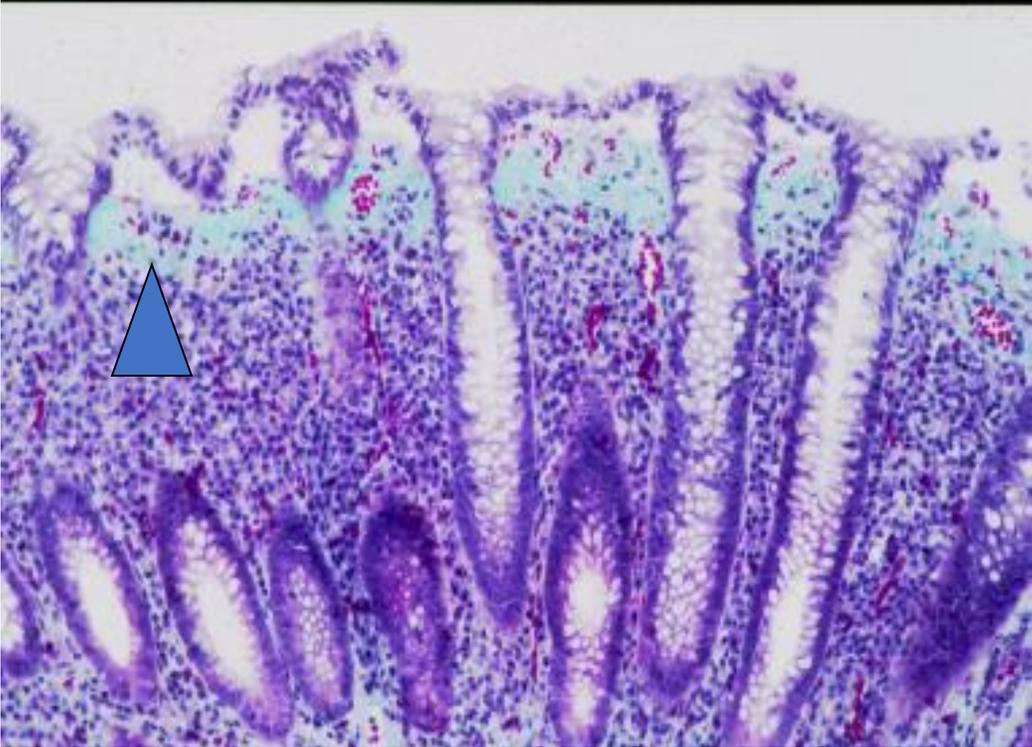

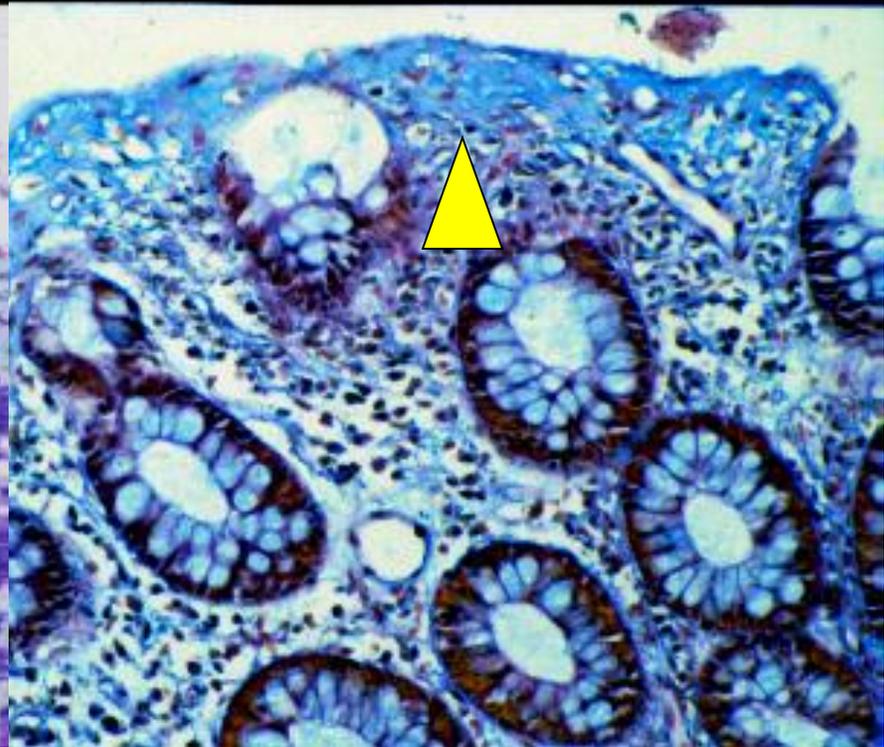

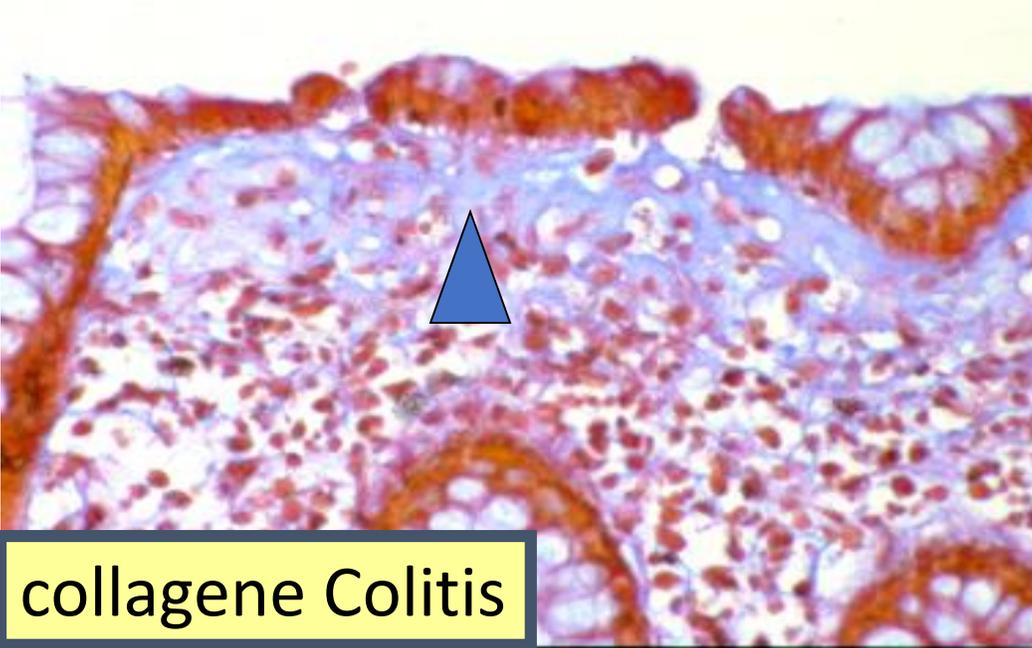

collagene Colitis



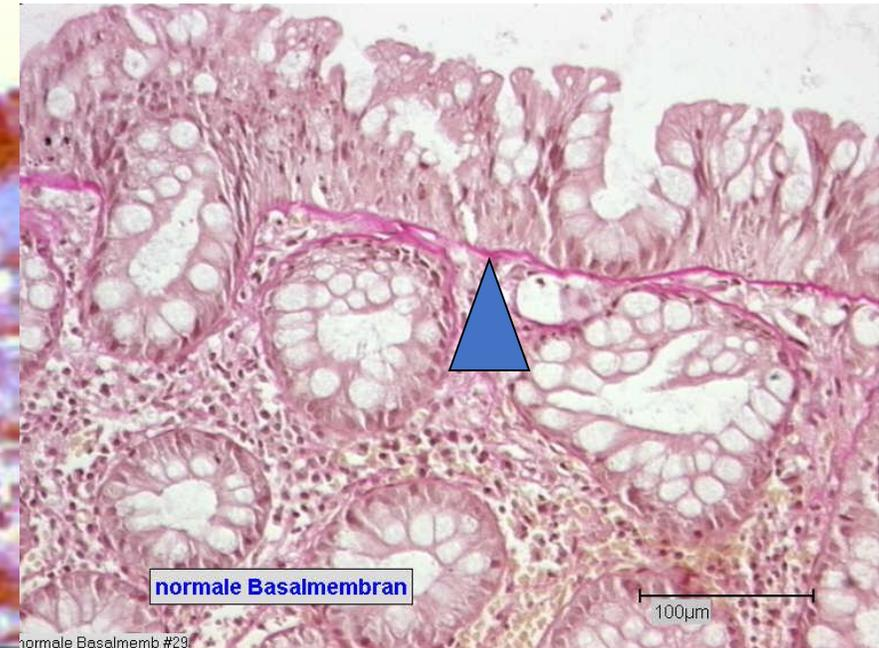

normale Basalmembran

100µm

normale Basalmemb #29